

Inductive Role of Collagen Type IV During Nephrogenesis in Mice

Mehdi Jalali,¹ Mohammad Reza Nikravesht,¹ Abbas Ali Moeen,²
 Mohammad Hassan Karimfar,³ Shahin Saidinejat,¹ Shabnam Mohammadi,¹
 Houshang Rafighdoost⁴

Introduction: During nephrogenesis, transition of mesenchyme to the epithelium of tubules and glomeruli occurs via the interaction of ureteral bud and metanephric mesenchyme. The distribution pattern of collagen type IV suggests that a regulated balance of activities is required to facilitate migration of the ureteral bud branches into the mesenchyme and to control early extracellular matrix changes during tubulogenesis. We used a specific antibody for tracing collagen type IV basement membrane during renal tubules morphogenesis.

Materials and Methods: Twenty female Balb/C mice were divided randomly into 10 groups and were kept until finding vaginal plug was as an indicator of day zero of pregnancy. Twelve pregnant mice were sacrificed by cervical dislocation in one of gestational days 13 to 18 and their fetuses were fixed, serially sectioned, and underwent immunohistochemical study for tracing of collagen type IV in basement membrane of glomeruli. The same processes were used for kidneys preparation on postnatal days 5, 10, 15, and 20 in newborns of 2 mothers for each day.

Results: Collagen type IV showed weak reaction on day 14 of gestation in tubular basement membrane. The amount of collagen increased continuously until the following days of fetal life and of the first 5 postnatal days in basement membrane. After this period, collagen type IV reaction did not show significant change in newborns.

Conclusion: These results indicate that developmental changes in various nephron segments from most immature stages to most differentiated structures are dependent on the collagen type IV expression.

Keywords: collagen type IV, basement membrane, kidneys

¹Department of Anatomy, School of Medicine, Mashhad University of Medical Sciences, Mashhad, Iran

²Department of Anatomy, School of Medicine, Zabol University of Medical Sciences, Zabol, Iran

³Department of Anatomy, School of Medicine, Qazvin University of Medical Sciences, Qazvin, Iran

⁴Department of Anatomy, School of Medicine, Zahedan University of Medical Sciences, Zahedan, Iran

Corresponding Author:
 Houshang Rafighdoost, PhD
 Department of Anatomy, School of Medicine, Zahedan University of Medical Sciences, Zahedan, Iran
 Tel: +98 915 143 1492
 Fax: +98 541 341 4574
 E-mail: rafighdoosth@yahoo.com

Received January 2009
 Accepted August 2009

*Urol J. 2009;6:289-94.
 www.uj.unrc.ir*

INTRODUCTION

Previous studies have shown that various types of collagen have been found in tissues so far, and different structures of polypeptides are responsible for varieties of collagens.⁽¹⁾ Tropocollagen molecules hold together and form collagen fibers.⁽²⁾ The ends of adjacent molecules overlap each other.

These arrangement cause stretch and stability for collagen fibers.⁽³⁾ In spite of the fact that other collagens have fibril or reticular structure, collagen type IV has an unpolymerized structure and it is the main component of basement membranes (BMs).⁽⁴⁾ Although other proteins such as laminin and fibronectin play a crucial role, collagen type IV is the most

abundant composition of the BM and play a key role in formation of the BM.⁽⁵⁾

During formation of metanephrose, the ureteral bud grows into the metanephric mesenchyme and division of it begins continually, and branches up to collecting tubule form during tubules morphogenesis.⁽⁶⁾ This stage is about embryonic day 11 in mouse (equal to the 5th week in human).⁽⁷⁾ The embryologic studies show that the distal end of collecting tubules causes induction effects on mesenchyme cells of metanephric blastoma and transit to metanephric tubules on the 13th embryonic day.⁽⁸⁾ In this stage, the distal part of tubules forms when the proximal part evaginates by differentiated bowman capsule. During next days of development, different parts of a nephron, consisting of renal corpuscles, proximal convoluted tubule, loop of Henle, and distal convoluted tubules, will develop and associate with collecting tubules.⁽⁹⁾ Some studies have shown that fibroblasts are responsible for producing amino acids that synthesize procollagen molecules.⁽¹⁰⁾ These molecules alter to tropocollagens by procollagen peptidase enzyme. Polymeric tropocollagens produce collagen and prevent from collagen distribution by hyaluronic acid and help to deposit in BM.⁽¹⁰⁾ Extracellular matrix and tubular BM contribute to form nephrons during kidney tubule morphogenesis. The present investigation was carried out to demonstrate collagen type IV expression and distribution pattern in nephron morphogenesis and its structural changes from immature nephron to differentiated nephron.

MATERIALS AND METHODS

Study Subjects

Twenty virgin female Balbc/c mice were divided randomly into 10 groups and finding vaginal plug was designated as day zero of pregnancy. Two pregnant mice were anesthetized by chloroform and were sacrificed by cervical dislocation during gestational day 13 to 18. The kidneys of the fetuses were collected and were processed for histological studies. The similar processes were used for newborns on postnatal days 5, 10, 15,

and 20. Finally, all samples of fetuses and new borns were placed in paraffin blocks and sectioned serially at a thickness of 7 μm . The study protocol complied with the national ethics regulations for studying on animal models, and was approved by the local ethics committee.

Methods

After deparaffination and rehydration, sections of kidneys were washed twice for 5 minutes with Tris buffer (containing 1.5% sodium chloride at a pH of 7). Nonspecific antibodies were blocked with 3% Triton X-100 and goat serum for 3 hours. For blocking endogenous peroxidases activity, the sections were treated with 3% H_2O_2 -methanol for 1 hour and were incubated with the antibody collagen type IV (conjugated with horse radish peroxidase) at a dilution of 1:50 overnight. Then, the sections were again placed in Tris buffer solution containing 3% Triton and 2% goat serum and were washed three times for 10 minutes with Tris buffer. After this stage, the sections were placed for 15 minutes in Di-aminobenzidine containing 0.03% H_2O_2 , and after washing, the samples were counterstained with hematoxylin. The sections were mounted with glycerol gel. In this method, collagen would show positive reaction according to the amount of appearance and the rate of reaction, from light to dark brown. Because collagen immunoreaction is a proper index for determination of its density, Firth and Reade's method was used for grade staining.⁽¹¹⁾ This grading was scored ranging from zero to 4+ in conformity with the severity of reaction, corresponding to negative, weak, moderate, strong, and highly strong. Images of different regions of the kidneys were captured by a camera microscope and the intensity of staining was graded by two separate individual according to the above method.⁽¹¹⁾

Statistical Analyses

Statistics analyses of the results were completed by using the SPSS (Statistical Package for the Social Sciences, version 11.5, SPSS Inc, Chicago, Illinois, USA) and data analyses were done using the nonparametric Kruskal-Wallis test and

Mann-Whitney *U* test. *P* values less than .05 were considered significant.

RESULTS

Although the mesenchyme cells were enclosed by the ureteral bud in embryonic day 13 and rudimentary tubules were observed, collagen type IV could not be found in any part of the developing nephron. In addition, there was no such reaction in different parts of metanephrose (Figure 1, Left). The first immunostaining was weakly detected around day 14 of gestation in distal tubular BM and vessels in kidney parenchyma, whereas the BMG did not show

any reaction (Figure 1, Middle). The intensity of staining increased on day 15 of gestation in the distal tubular BM, proximal tubular BM, and cortical regions of the glomerulus (Figure 1, Right). The amount of collagen increased continuously on day 16 of gestation in different parts of the tubular BM (Figure 2, Left). The intensity of reaction increased gradually until day 18 of gestation not only in the BM of epithelial cells, but also in the tufts of the capillary (Figure 2, Middle). The amount of collagen increased continuously until 5 days postnatal in the BM (Figure 2, Right), but no remarkable change was recorded afterwards in the newborns (Table).

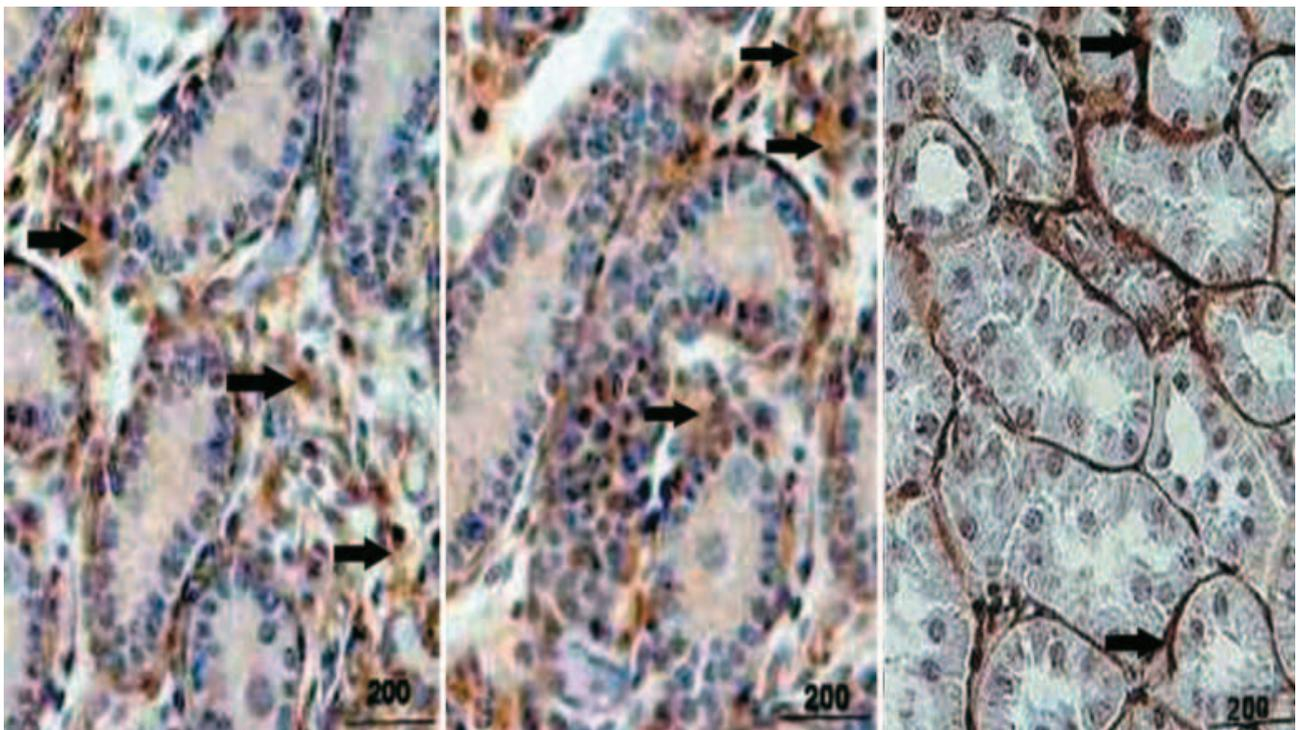

Figure 2. Sections through kidney tubules on 16, 18, and 5 postnatal days (left to right, respectively). The amount of collagen increased continuously with development of kidney tubules. The reaction changes from light to dark brown are represents the strong staining.

Lens components Collagen Type IV Reaction During Nephrogenesis*

Day	Distal Tubular Basement Membrane	Proximal Tubular Basement Membrane	Cortical Regions of Glomerulus	Vessels
Embryonic				
13	-	-	-	-
14	+	-	-	+
15	++	++	-	+++
18	++	++	++	+++
Postnatal				
5	++++	++++	++	++++

*This gradation was scored ranging from negative to 4+ in conformity with the severity of reaction from negative, weak, moderate, strong, and highly strong.

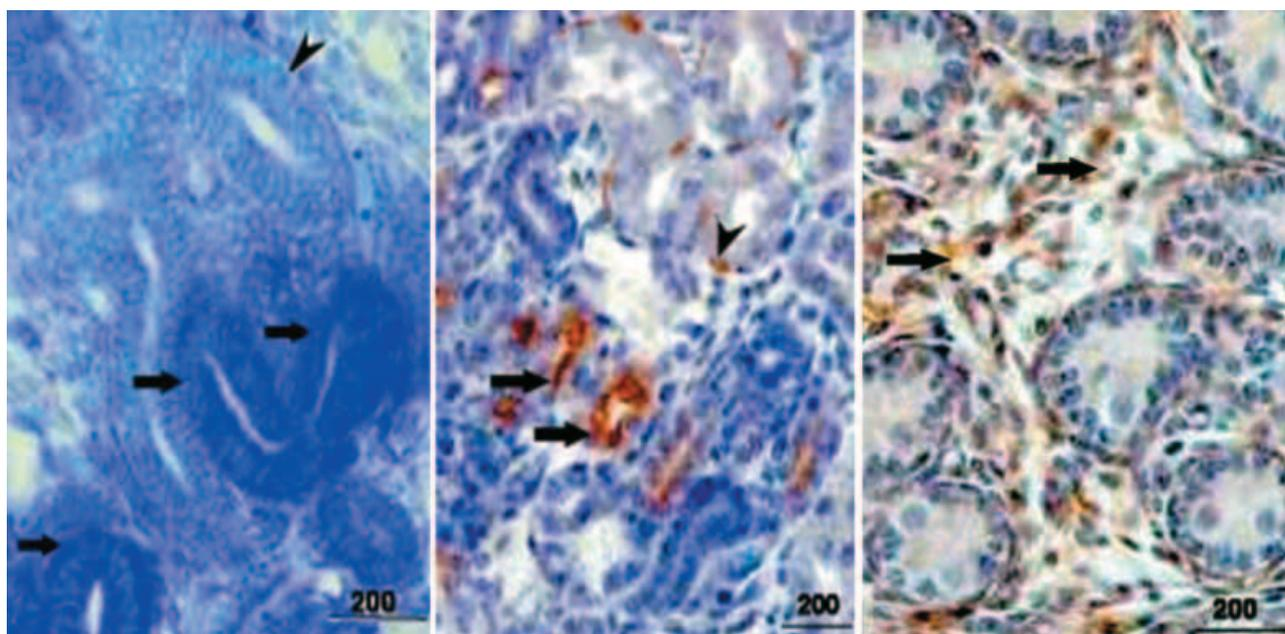

Figure 1. Cross-sections through the kidney during days 13 to 15 of gestation (left to right, respectively). **Left,** No reaction of collagen could be found in any part of the kidney; distal tubules (arrow heads) and collecting tubules (arrows). **Middle,** The first reaction was observed on day 14 of gestation in tubular basement membrane (arrowheads) and increased in vessel sections (arrow). **Right,** This labeling was detected identically in basement membrane as well as extracellular matrix.

DISCUSSION

The appearance and high density of collagen type IV during tubules morphogenesis represents that kidney formation is dependent on specific molecules, of which collagen type IV is the most important.⁽¹²⁻¹⁴⁾ Basement membrane is a specialized region of extracellular matrix that consists of different components, such as proteins and carbohydrates. This substance usually comprises from collagen types IV and V, laminin, fibronectin, and sulfated and nonsulfated glycosaminoglycans.⁽¹⁵⁻¹⁷⁾ Collagen is the most abundant composition of the BM and among its different types, type IV is the main structural component of the BM. Studies have shown that different types of collagen had widespread distribution, whereas collagen type IV was specifically found in the BMs of epithelial tissues such as the endothelium of vessels, gastrointestinal tract, kidney tubules, and glomerulus.⁽¹⁸⁻²⁰⁾ On the other hand, although collagen type IV is not distinguished with routine histological staining, immunohistochemistry technique showed that the immune reaction of collagen begins when nephrons structure forms. This confirms that interactions of tubular structures

lead to induction of collagen synthesis and help to provide a bed of BM.⁽²¹⁾ The appearance of collagen type IV in distal tubular and proximal tubular BM and BM of glomeruli indicates that in addition to serving structural role, collagen plays roles for exchange of substance and glomerular filtration in tubular BM and BM of glomeruli.⁽²²⁾ The composition of collagen type IV in different stages of development is required for proper function of the kidney in filtration and exchange of substances.⁽²³⁾ An intact BM contributes to selective absorption of molecules as a filter.⁽²⁴⁾ It seems damage to collagen type IV results in functional and structural defects in the kidney. For example, in diabetes mellitus, collagen changes cause thickening of the BM that can affect kidneys' filtration rate seriously.^(25,26) Our results indicated the amount of collagen did not change after final development of tubules. These data may refer to this fact that if a high density of collagen increases continuously during postnatal days, it may cause thickening of the BM and kidney dysfunction.⁽²⁷⁾ For example, age-related changes in tissues and hyperglycemia in diabetes mellitus result in a high density of collagen type IV and other components of the BM.⁽²⁸⁾ Hence, it

seems epithelium arrangement of kidney tubules and proper function of nephrons are dependent upon BM synthesis.

CONCLUSION

Collagen type IV, one of the most remarkable structures of the BM, is synthesized under induction mechanisms and it presents close to the primordial of rudimentary tubules. The first sign of collagen was detected on day 14 of gestation in the BM and increased in next day, which suggests that tubular development is dependent on components of BM formation such as collagen type IV. After birth, when nephrons are developed, collagen density did not show any changes in newborns.

ACKNOWLEDGEMENTS

We thank both Mashhad and Zabol Universities of Medical Sciences for their cooperation. Also, we are grateful to Ms Motajadded from histology laboratory of the medical school for her technical assistance.

FINANCIAL SUPPORT

This study was a collaborative research project of Mashhad University of Medical Sciences and Zabol University of Medical Sciences. It was funded by Zabol University research deputy.

CONFLICT OF INTEREST

None declared.

REFERENCES

- Bergijk EC, Van Alderwegen IE, Baelde HJ, et al. Differential expression of collagen IV isoforms in experimental glomerulosclerosis. *J Pathol.* 1998;184:307-15.
- Poschl E, Schlotzer-Schrehardt U, Brachvogel B, Saito K, Ninomiya Y, Mayer U. Collagen IV is essential for basement membrane stability but dispensable for initiation of its assembly during early development. *Development.* 2004;131:1619-28.
- Lauer-Fields JL, Minond D, Brew K, Fields GB. Application of topologically constrained mini-proteins as ligands, substrates, and inhibitors. *Methods Mol Biol.* 2007;386:125-66.
- Hasegawa H, Naito I, Nakano K, et al. The distributions of type IV collagen alpha chains in basement membranes of human epidermis and skin appendages. *Arch Histol Cytol.* 2007;70:255-65.
- Sund M, Maeshima Y, Kalluri R. Bifunctional promoter of type IV collagen COL4A5 and COL4A6 genes regulates the expression of alpha5 and alpha6 chains in a distinct cell-specific fashion. *Biochem J.* 2005;387:755-61.
- Bernstein J, Cheng F, Roszka J. Glomerular differentiation in metanephric culture. *Lab Invest.* 1981;45:183-90.
- UNSW Embryology [web site on the Internet]. Hill M. Mouse development stages. University of South Wales [cited 12 October 2009]. Available from: <http://embryology.med.unsw.edu.au/Otheremb/mouse1.htm>
- Yamagata M, Kimoto A, Michigami T, Nakayama M, Ozono K. Hydroxylases involved in vitamin D metabolism are differentially expressed in murine embryonic kidney: application of whole mount in situ hybridization. *Endocrinology.* 2001;142:3223-30.
- Barasch J, Yang J, Ware CB, et al. Mesenchymal to epithelial conversion in rat metanephros is induced by LIF. *Cell.* 1999;99:377-86.
- Favor J, Gloeckner CJ, Janik D, et al. Type IV procollagen missense mutations associated with defects of the eye, vascular stability, the brain, kidney function and embryonic or postnatal viability in the mouse, *Mus musculus*: an extension of the Col4a1 allelic series and the identification of the first two Col4a2 mutant alleles. *Genetics.* 2007;175:725-36.
- Firth NA, Reade PC. The prognosis of oral mucosal squamous cell carcinomas: a comparison of clinical and histopathological grading and of laminin and type IV collagen staining. *Aust Dent J.* 1996;41:83-6.
- Berkholtz CB, Lai BE, Woodruff TK, Shea LD. Distribution of extracellular matrix proteins type I collagen, type IV collagen, fibronectin, and laminin in mouse folliculogenesis. *Histochem Cell Biol.* 2006;126:583-92.
- Wu ZZ, Li P, Huang QP, Qin J, Xiao GH, Cai SX. Inhibition of adhesion of hepatocellular carcinoma cells to basement membrane components by receptor competition with RGD- or YIGSR-containing synthetic peptides. *Biorheology.* 2003;40:489-502.
- Guinec N, Dalet-Fumeron V, Pagano M. "In vitro" study of basement membrane degradation by the cysteine proteinases, cathepsins B, B-like and L. Digestion of collagen IV, laminin, fibronectin, and release of gelatinase activities from basement membrane fibronectin. *Biol Chem Hoppe Seyler.* 1993;374:1135-46.
- David L, Nesland JM, Holm R, Sobrinho-Simoes M. Expression of laminin, collagen IV, fibronectin, and type IV collagenase in gastric carcinoma. An immunohistochemical study of 87 patients. *Cancer.* 1994;73:518-27.
- De Rosa G, Barra E, Guarino M, Staibano S, Donofrio V, Boscaio A. Fibronectin, laminin, type IV collagen distribution, and myofibroblastic stromal reaction in aggressive and nonaggressive basal cell carcinoma. *Am J Dermatopathol.* 1994;16:258-67.
- Nakano K, Naito I, Momota R, et al. The distribution of type IV collagen alpha chains in the mouse ovary and its correlation with follicular development. *Arch Histol Cytol.* 2007;70:243-53.

18. Merjava S, Liskova P, Jirsova K. [Immunohistochemical characterization of collagen IV in control corneas and in corneas obtained from patients suffering from posterior polymorphous corneal dystrophy]. *Cesk Slov Oftalmol*. 2008;64:115-9. Czech.
19. Sato H, Naito I, Momota R, et al. The differential distribution of type IV collagen alpha chains in the subepithelial basement membrane of the human alimentary canal. *Arch Histol Cytol*. 2007;70:313-23.
20. Khoshnoodi J, Pedchenko V, Hudson BG. Mammalian collagen IV. *Microsc Res Tech*. 2008;71:357-70.
21. Hartman HA, Lai HL, Patterson LT. Cessation of renal morphogenesis in mice. *Dev Biol*. 2007;310:379-87.
22. Carone FA, Butkowski RJ, Nakamura S, Polenakovic M, Kanwar YS. Tubular basement membrane changes during induction and regression of drug-induced polycystic kidney disease. *Kidney Int*. 1994;46:1368-74.
23. Monaghan P, Warburton MJ, Perusinghe N, Rudland PS. Topographical arrangement of basement membrane proteins in lactating rat mammary gland: comparison of the distribution of type IV collagen, laminin, fibronectin, and Thy-1 at the ultrastructural level. *Proc Natl Acad Sci U S A*. 1983;80:3344-8.
24. Sasaki H, Kishiye T, Fujioka A, Shinoda K, Nagano M. Effects of extracellular matrix macromolecules on the differentiation of plasma membrane structure in cultured astrocytes. *Cell Struct Funct*. 1996;21:133-41.
25. Miner JH, Sanes JR. Molecular and functional defects in kidneys of mice lacking collagen alpha 3(IV): implications for Alport syndrome. *J Cell Biol*. 1996;135:1403-13.
26. Carlson EC, Audette JL, Veitenheimer NJ, Risan JA, Laturnus DI, Epstein PN. Ultrastructural morphometry of capillary basement membrane thickness in normal and transgenic diabetic mice. *Anat Rec A Discov Mol Cell Evol Biol*. 2003;271:332-41.
27. Schafer K, Bader M, Gretz N, Oberbaumer I, Bachmann S. Focal overexpression of collagen IV characterizes the initiation of epithelial changes in polycystic kidney disease. *Exp Nephrol*. 1994;2:190-5.
28. Abrass CK, Spicer D, Raugi GJ. Induction of nodular sclerosis by insulin in rat mesangial cells in vitro: studies of collagen. *Kidney Int*. 1995;47:25-37.
29. Zent R, Yan X, Su Y, et al. Glomerular injury is exacerbated in diabetic integrin alpha1-null mice. *Kidney Int*. 2006;70:460-70.
30. Nicoloff G, Baydanoff S, Petrova C, Christova P. Serum antibodies to collagen type IV and development of diabetic vascular complications in children with type 1 (insulin-dependent) diabetes mellitus. A longitudinal study. *Vascul Pharmacol*. 2002;38:143-7.